# ENZIAN 2012

Klassifikation der tief infiltrierenden Endometriose (erarbeitet von der Stiftung Endometriose Forschung, SEF)

## Lokalisation A, B oder C

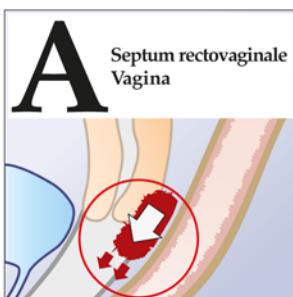

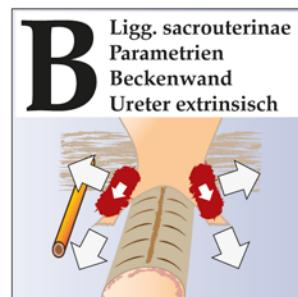

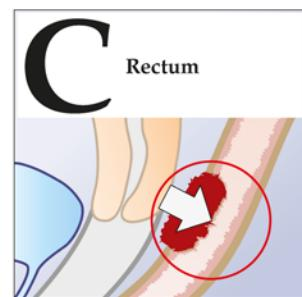

## Stadium

**1**  
 $< 1 \text{ cm}$



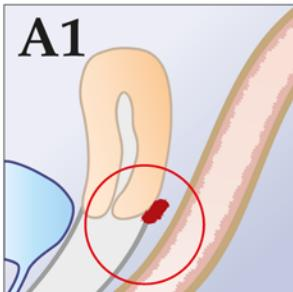

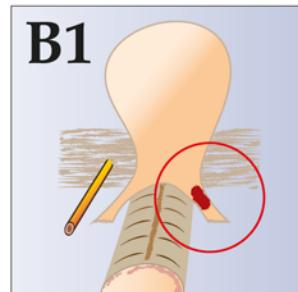

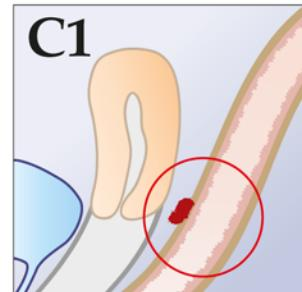

**2**  
 $1 - 3 \text{ cm}$

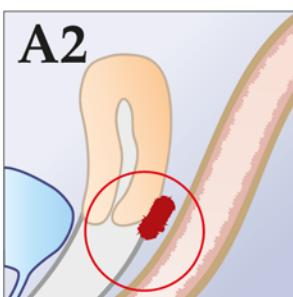

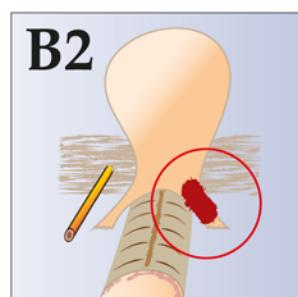

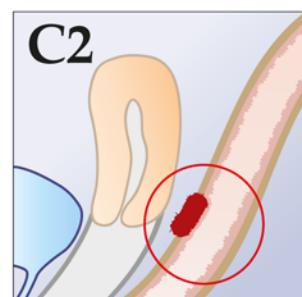

**3**  
 $> 3 \text{ cm}$



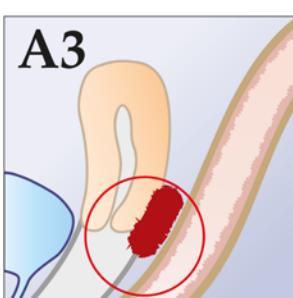

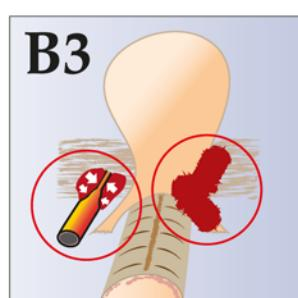

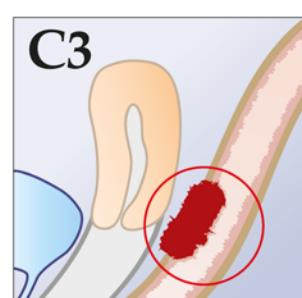

## F

Uterine  
bzw. andere  
extragenitale  
tiefinfiltrierende  
Endometriose



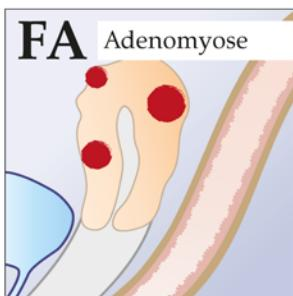

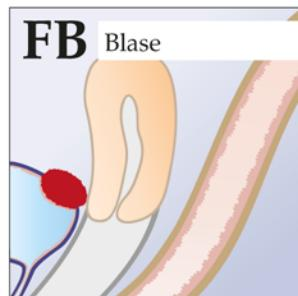

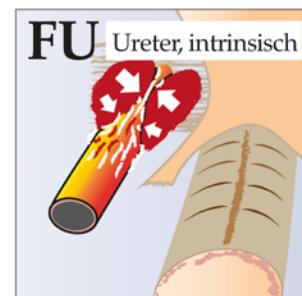

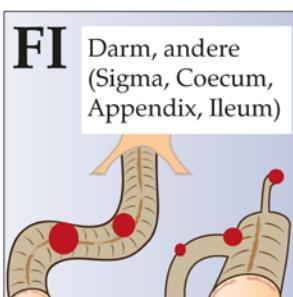

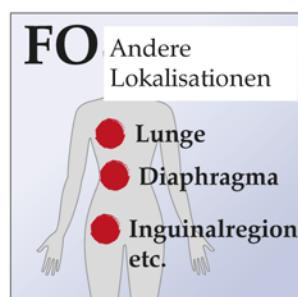

© Keckstein

# ENZIAN 2012

Classification of Deep Infiltrating Endometriosis (according to the Endometriosis Research Foundation, SEF)

## Compartment

A, B or C

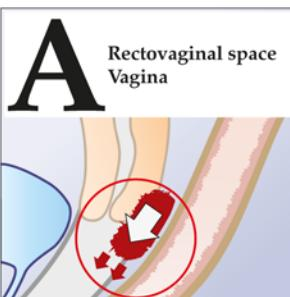

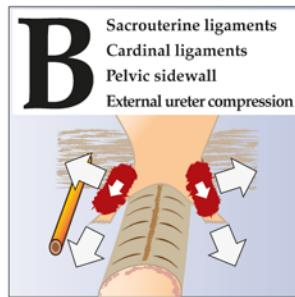

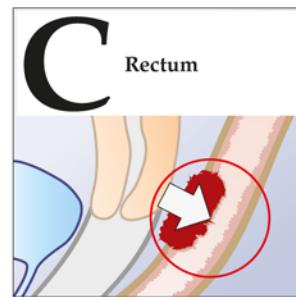

## Level

**1**  
 $< 1 \text{ cm}$



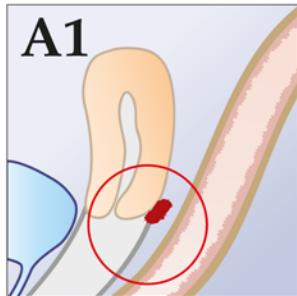

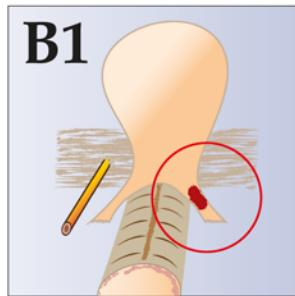

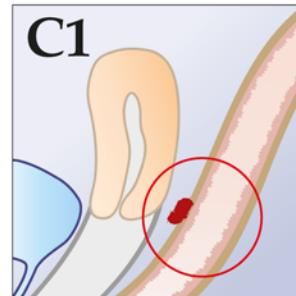

**2**  
 $1 - 3 \text{ cm}$

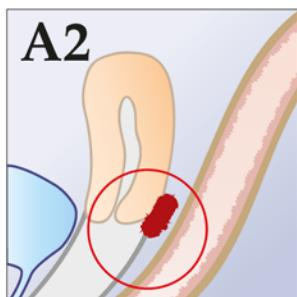

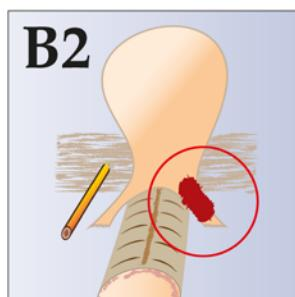

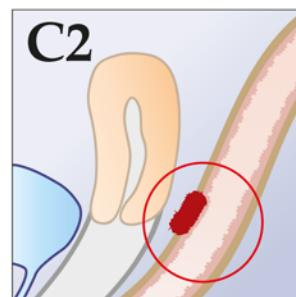

**3**  
 $> 3 \text{ cm}$



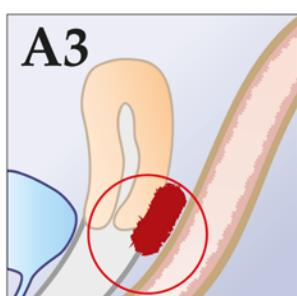

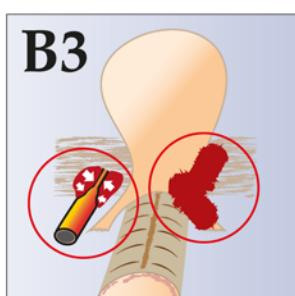

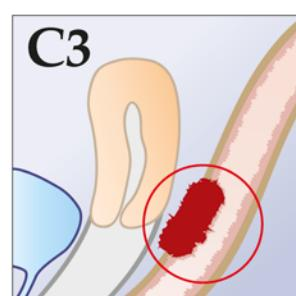

## F

Uterine  
and other  
extragenital  
deep infiltrating  
endometriosis



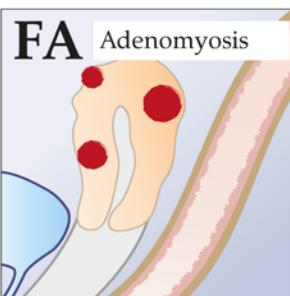

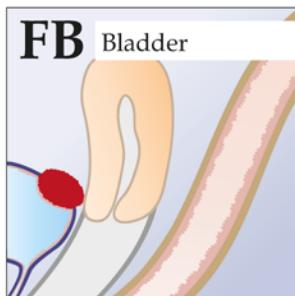

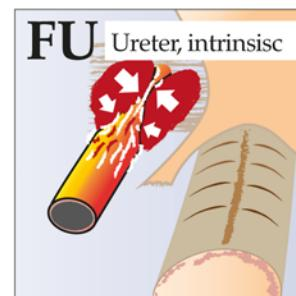

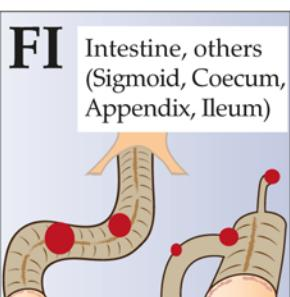

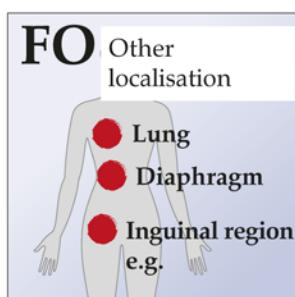

© Keckstein